

# Best Practices for Age-Related Macular Degeneration (AMD) Therapy

Němec Pavel<sup>1,2</sup>, Vysloužilová Daniela<sup>3</sup>, Hejsek Libor<sup>4</sup>,  
Němčanský Jan<sup>5,6</sup>, Studnička Jan<sup>4,7</sup>

<sup>1</sup>Lexum – eye clinics, Czech Republic

<sup>2</sup>1<sup>st</sup> Faculty of Medicine, Charles University in Prague, Czech Republic

<sup>3</sup>Department of Ophthalmology, University Hospital Brno Bohunice and Faculty of Medicine, Masaryk University, Czech Republic

<sup>4</sup>Department of Ophthalmology, University Hospital Hradec Králové and Faculty of Medicine in Hradec Králové, Charles University, Czech Republic

<sup>5</sup>Department of Ophthalmology, University Hospital Ostrava, Czech Republic

<sup>6</sup>Department of Craniofacial Sciences, Faculty of Medicine, University of Ostrava, Czech Republic

<sup>7</sup>VISUS, spol. s.r.o., Czech Republic

Submitted to the editorial board: October 14, 2025

Accepted for publication: October 25, 2025

Available on-line: December 10, 2025

*The authors of the paper declare that the creation and topic of the professional communication and its publication are not in conflict of interest and are not supported by any pharmaceutical company.*



MUDr. Pavel Němec

*Correspondence address:*  
Lexum – síť očních klinik  
Antala Staška 1670/80  
140 00 Praha 4  
Czech Republic  
E-mail: nemec@lexum.cz

## SUMMARY

Age-related macular degeneration is one of the leading causes of severe loss of sight in developed countries. Diagnostic procedures have developed dramatically in recent years, and modern imaging methods have contributed to improved options for population screening, targeted diagnostics, and monitoring of the treatment process.

At the same time, new treatment options have also been developing rapidly.

The recommended procedures summarize the current knowledge with the aim of unifying procedures for the diagnosis, classification, and treatment of age-related macular degeneration (AMD).

**Key words:** age-related macular degeneration, anti-vascular endothelial growth factor, choroidal neovascular membrane, macular neovascularization, diagnostics, treatment, recommended procedures

*Čes. a slov. Oftal., 81, 2025, No. x, p.*

## 1. Introduction

Age-related macular degeneration (AMD) is one of the most common ocular pathologies occurring in persons aged over 50 years. This disease affects the central part of the retina and may cause severe deterioration or complete loss of sight [1–5].

The most recent epidemiological meta-analyses confirm a higher prevalence of this disease in the Europid (Caucasian) race than in Hispanics, Asians and Africans. The prevalence of AMD is stated at 12.33% in Europeans, 7.53% in Africans and 7.38% in Asians [6].

Worldwide AMD affects 196 million people (2020), with an increase to 288 million projected by 2040 [6].

The diagnosis of the disease is the outcome of a basic ophthalmological examination and a broad spectrum of imaging methods, which have undergone a dramatic development in recent years, and have thereby contributed to faster and improved diagnosis and

aided therapeutic decision-making.

With regard to the classification that we present in further detail in the text below, it is estimated that 85% of patients have the “dry” form of the disease [6] (better characterized by the description “progressive degenerative form without neovascularization”). Approximately 15% of patients with AMD then progress to “wet” form, associated with the onset of choroidal neovascularization (CNV). It is the wet (neovascular) form that is responsible for approximately 90% of cases with the most severe affliction of visual functions – visual acuity (VA) lower than 6/60 [6].

Treatment of AMD is targeted at slowing or halting the progressive deterioration of visual functions and on minimizing the impact of the disease on patients’ quality of life.

Prevention, genetic intervention and treatment of the dry form of the disease, in particular the terminal phase in the form of geographical atrophy, have recently been the focus of the greatest interest within the entire com-

plex of considerations concerning therapy. Intravitreal application of anti-VEGF preparations is now considered the standard treatment for neovascular form of AMD [7].

Most of the currently recommended procedures for the treatment of AMD [8–10] are targeted at timely diagnosis and adequate individualized therapeutic intervention. In the near future it will undoubtedly be necessary to incorporate programs with automated assessment into the process of timely identification of the disease, including the use of artificial intelligence.

## 2. Characteristics of AMD

Age-related macular degeneration is the chief cause of severe, often irreversible damage to sight in developed countries. The primary (non-influenceable) risk factors for the development of AMD include: increasing age, European race and genetic factors [11]. A series of clinical trials have demonstrated that the chief influenceable risk factor is smoking [12,13]. Other factors have also been considered – hypertension, cardiovascular health, Body Mass Index (BMI), diabetes mellitus (DM), intake of antioxidants and socio-economic status. Although we take these factors into account, no statistically significant dependency has been demonstrated [14–17]. With regard to both types of risk factors, today it is evident that the non-influenceable factors are decisive, and particularly that genetic predisposition is quite unambiguously the most decisive factor. Genetic influence contributes in as many as 55% of cases to the overall risk of development of the disease [18,19].

Age-related macular degeneration is characterized by one or more of the following symptoms [8]:

- presence of reticular pseudodrusen or small and medium-sized drusen (> 63 µm in diameter)
- presence of large drusen (> 125 µm in diameter) or drusenoid ablations of the retinal pigment epithelium
- abnormalities of the retinal pigment epithelium – weakening, irregularity (hypopigmentation, hyperpigmentation or fragmentation), atrophic defects of the retinal pigment epithelium (RPE)
- changes of the vascular complex – disorders and irregularities of the deep capillary plexus of the retinal circulation, changes (weakening and thinning) of the choriocapillaris
- presence of advanced pathologies: geographical atrophy (GA) of the RPE and outer layers of the retina
- choroidal neovascularization (CNV type I–III) with all associated manifestations (growth of neovascular membrane, presence of intraretinal and subretinal fluid, RPE ablation, hemorrhage, rupture of RPE, fibrosis or macular atrophy)

Normal, age-related changes in the central region of the retina as a consequence of ageing are a common manifestation of changes in the outer neuroretina, in the RPE, in the Bruch's membrane and in the choriocapillaris [20].

These are:

- reduction of density and changes of distribution of the photoreceptors
- depletion of melanin granules, accumulation of lipofuscin and other residual bodies in the RPE cells

- changes in the basal membrane of the RPE – accumulation of deposits between the membrane of the RPE cell and its basal membrane (basal laminar deposits)
- accumulation of lipoprotein deposits between the basal membrane of the RPE and the Bruch's membrane, with subsequent formation of drusen
- progressive involution changes in the choriocapillaris

These phenomena are physiologically linked with age and do not come within the designation of the pathological unit of AMD, though they are typically present in the pre-stage of its development.

## 3. Classification of AMD

The modern classification of AMD is derived from the classic texts by Gass [21] and Ryan [22], taking into account the classification according to the AREDS study [23]. This synthesis of previous classifications contains material compiled by a group of leading vitreoretinal specialists from 2013 [20].

In these Best Practices we use the classification of AMD according to the unified panel of specialists [20] and according to the AREDS study [23].

**3.1 No AMD** changes (AREDS category 1): macula without drusen whatsoever or with a few small extrafoveal drusen (drusen smaller than 63 µm).

**3.2 Early AMD** (AREDS category 2): presence of small drusen (< 63 µm), small number of medium-sized drusen (63–125 µm) or minimal changes of the retinal pigment epithelium. The risk of progression within a 10-year time frame is relatively low [20]. According to the AREDS study (observation 10 years), the risk of progression towards large drusen is approximately 15% [23].

**3.3 Intermediate AMD** (AREDS category 3): numerous medium-sized drusen or at least one large druse (≥ 125 µm) in one or both eyes, confluent soft drusen or geographic atrophy of the RPE and outer retinal layers not affecting the fovea. The average risk of progression within a 5-year time frame is 18% [20]. However, there may be large variability of the findings within this category.

**3.4 Advanced VPMD** (AREDS category 4): geographic atrophy affecting the fovea (terminal dry form of AMD), neovascular maculopathy – presence of CNV (of any type) or fibrosis of the foveal region. In this phase the visual functions of at least one of the patient's eyes are always affected. The risk of progression of the other eye to this late phase within a 5-year time frame is stated by various studies within the range of 22–50% (AREDS 35–50% [23,24], Beaver Dam Eye Study 22% [25,26], Submacular Surgery Trial 30–50% [27]). The deterioration of visual functions is slower in the case of geographic atrophy than in the case of progression of neovascular AMD.

### 3.4.1 Advanced AMD – atrophic macular degeneration, (geographic atrophy, GA)

Atrophic macular degeneration is a manifestation of progressive atrophy of the choroid (especially the choriocapillaris), retinal pigment epithelium and the structures of the outer retinal layers located above them.

In terms of AMD, geographic atrophy is responsible in total for approximately 10% of afflictions with a deterioration of VA to a level of 6/60 or lower [28]. Extrafoveal localization of GA does not diminish VA in either distance or near vision. Patients with borderline affliction of the foveola may have relatively good distance VA, although near visual functions are generally diminished. In the more advanced phases with full affliction of the fovea, there is a pronounced deterioration of VA in both near and distance vision. The speed of development of GA and the risk factors of progression which we pay particular attention to are size of the lesion, its localization, the number of deposits of atrophy, the character of the finding on autofluorescence and symmetry in both eyes [29–32].

### **3.4.2 Advanced AMD – neovascular/wet form AMD**

Neovascular AMD is characterized by the presence of choroidal or chorioretinal neovascularization, which is accompanied by typical signs: RPE elevation (serous, vascular, fibrovascular or hemorrhagic) RPE defects, degradation of the outer retinal layers, intraretinal or subretinal accumulation of fluid, hemorrhage and fibrotic remodeling of the macula.

At present we use the following division of types of CNV according to Gass [33] and Yanuzzi [34,35]:

#### **3.4.2.1 Choroidal neovascularization CNV type I (previously occult CNV)**

CNV I (occult neovascular membrane) is neovascularization dominantly localized beneath the RPE. The process undergoes a typical development and diagnostically can be identified in the following phases: RPE elevation without breach of the RPE and without changes of the retinal structure, more pronounced RPE elevation with combined content (serous – hemorrhagic – angioproliferative), weakening and defects of the RPE with infiltration beneath the sensory epithelium, defects of the retinal layers (disorders of outer layers, formation of edemas), in some cases progression of neovascularization to the retinal layers (mixed types of CNV), degradative microcysts in the receptor line (ONL) and microcysts in the zone of bipolar cells, inactive soft fibrosis of original CNV (scarring with atrophy of the outer retinal layers) [36].

##### **3.4.2.1.1 Choroidal neovascularization CNV type I – non-exudative type of occult CNV**

In this case CNV is not manifested in the usual signs of activity (hemorrhage, infiltration), and is clinically quiescent. The usual manifestation on a classic OCT scan is a “double layer sign” (flat, thin RPE ablation), on OCT angiography there is a finding of inactive CNV. Within one year a development of activity takes place in approximately 21% of cases. Inactive CNV type I (quiescent CNV) is also generally associated with a potentially protective effect against the development of geographic atrophy [37].

#### **3.4.2.2 Choroidal neovascularization CNV type II (previously classic CNV)**

The source of this neovascularization is again primarily choroidal, but the basic strain of neovascularization passes through the defective RPE and the branching of CNV itself is dominant over the RPE (sub and intraretinally).

A loosening of the retinal structures occurs in the surrounding area of CNV type II, with varying degrees of serous or serous-hemorrhagic infiltration. In the late phases fibrosis again occurs, with atrophy of the outer retinal layers and more pronounced breach of the adjacent structures [36].

#### **3.4.2.3 Chorioretinal neovascularization – CNV type III (retinal angiomatous proliferation – RAP)**

RAP is typically manifested in primary proliferation of the retinal blood vessels (region of the superficial and deep capillary plexus of the retinal circulation), and it is only later that CNV penetrates through further layers of the retina and anastomoses with secondary choroidal neovascularization. According to the degree of development of the finding, we observe only retinal thickening (edema, cysts and infiltration in all layers with potential serious ablation of the RPE), or later also RPE ablation with signs of choroidal CNV [36].

## **4. Diagnosis of AMD**

Diagnosis of AMD is founded on the following basic points: medical history, classic ophthalmological examination and imaging methods.

### **4.1 Medical history**

In connection with AMD it is of fundamental importance to record subjective symptoms (metamorphopsia, development of deterioration of central VA, data on disorders of color sense and contrast sensitivity), overview of systemic medication, ocular anamnesis (operations, refractive procedures, inflammations), family medical history with focus on AMD and social history (occupation, smoking).

### **4.2 Ophthalmological examination**

Determination of best corrected visual acuity (BCVA) in distance vision (it is of fundamental importance that these patients are tested on an ETDRS chart by a trained person under standard conditions) and in near vision, referential examination on Amsler grid, examination on slit lamp (anterior segment and possible context of deterioration of visual functions) and fundus biomicroscopy.

### **4.3 Imaging methods**

- a) Optical coherence tomography (OCT) is the basic and fundamental diagnostic imaging method for primary diagnosis and monitoring of the development of the pathology during treatment.
- b) Optical coherence tomography – angiography (angioOCT, OCTA) is a noninvasive method of imaging the vascular channel of the central retina for detection of any applicable presence of choroidal neovascularization.
- c) Color fundus photography.
- d) Autofluorescence of fundus (especially for detection of pathological and atrophic areas of RPE).
- e) Fluorescein angiography (FAG) – invasive method of imaging blood vessels of the retinal circulation using an intravenously applied contrast substance. In the era of OCTA it is now used only on a small number of patients with AMD in the case of diagnostic ambiguities.
- f) Indocyanine green (ICG) angiography – invasive method of imaging blood vessels of the choroidal

and retinal circulation using an intravenously applied contrast substance. Today it is used only on a minimal number of patients with AMD, again in the case of diagnostically ambiguous findings.

It is necessary to perform all the above examinations within the course of a single patient visit. The precise composition and use of the above methods is determined by the attending physician. In the case of monitoring and treatment of patients in the advanced phase of AMD, an OCT examination should be performed at every visit. Today angioOCT is also an important component of diagnosis in AMD. It is a highly suitable noninvasive method of detecting the complex of CNV before the commencement of therapy, after the conclusion of the loading phase of anti-VEGF treatment and subsequently at any time during tre-

atment and during subsequent monitoring of the patient. The other two methods mentioned above – FAG and ICG – are now performed only minimally in the case of AMD.

#### 4.4 Genetic diagnosis

Methods of genetic diagnosis are now coming to the forefront of interest – in particular of the two main genes CFH and ARMS2/HTRA [18,38]. However, at present the American Academy of Ophthalmology (AAO) recommends proceeding with restraint in genetic diagnosis until the significance for the prognosis and therapeutic response is confirmed [8].

#### 5. Treatment of AMD

Treatment of AMD is targeted at slowing and stabilizing the deterioration of visual functions, and on mini-



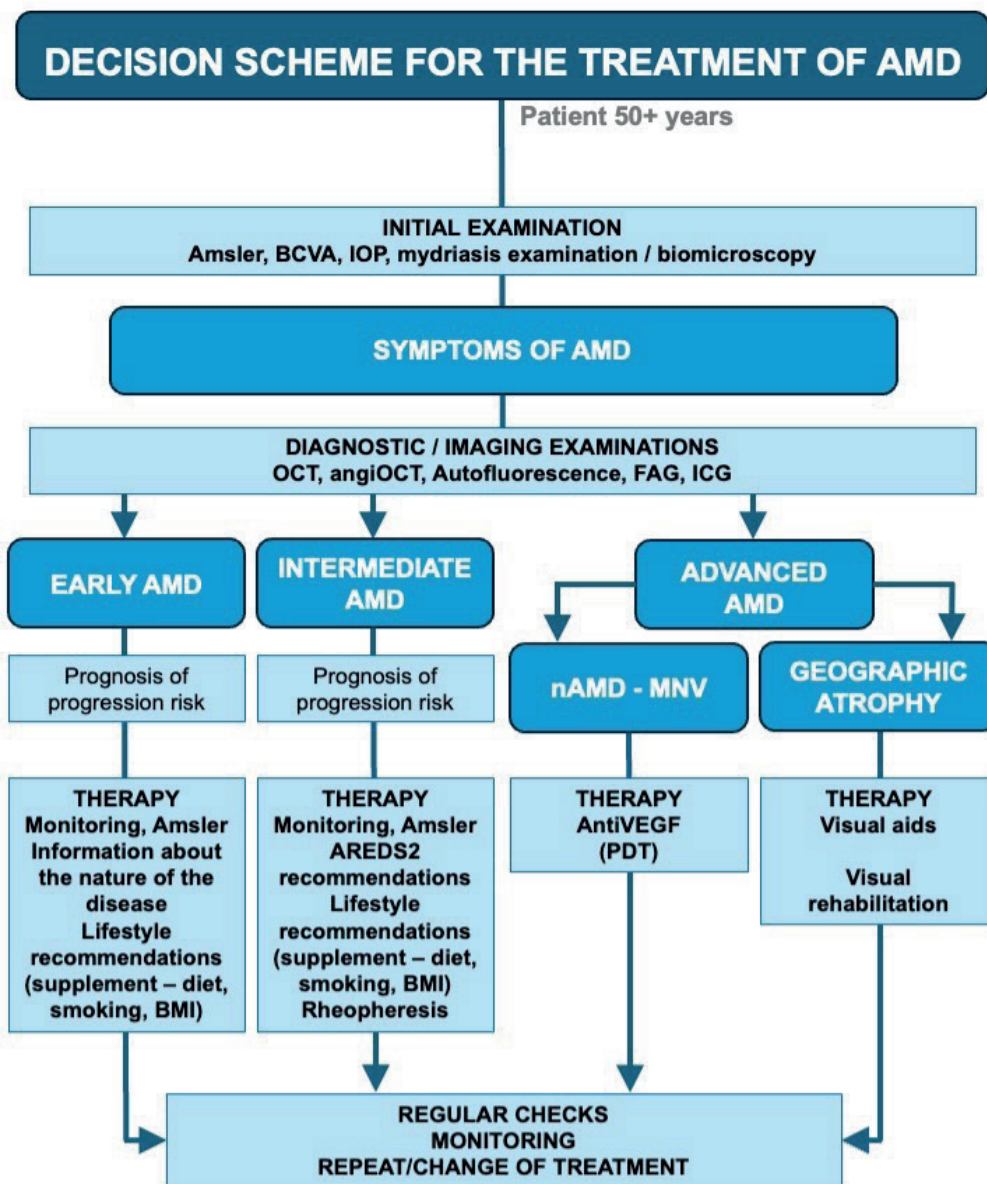

**Figure 1.** Decision-making framework for the treatment of AMD

AMD – age-related macular degeneration, BCVA – best-corrected visual acuity, IOP – intraocular pressure, OCT – optical coherence tomography, FAG – fluorescence angiography, ICG – angiography with indocyanine green, nAMD – neovascular AMD, MNV – macular neovascular membrane, BMI – body mass index, AREDS – study, VEGF – vascular endothelial growth factor, PDT – photodynamic therapy

mizing the impact of the disease on patients' quality of life (Figure 1).

### 5.1. Early AMD

In this phase we educate the patient about the disease and can provide basic information about the prognosis based on the individual finding. We recommend quitting smoking (strong level of evidence), reducing obesity and excess weight (BMI), stabilizing blood pressure (control of arterial hypertension – medium level of evidence). The influence of cataract surgery, UV radiation and blue light emission from electronic devices is not conclusive (weak level of evidence). Similarly, no fundamental influence of kinetic activity has been demonstrated [11–17]. The current knowledge also does not support the influence of systemic use of a combination of antioxidants, vitamins and minerals for reducing or slowing progression from the early to the intermediate form of AMD [39].

### 5.2 Intermediate AMD and advanced AMD without CNV

The randomized, multicentric, double-blind and placebo-controlled trial AREDS2 demonstrated the effectiveness of systemic therapy in slowing the progression of the disease from intermediate to advanced AMD [40,41]. Effective supportive therapy according to the AREDS2 trial contains (daily doses): vitamin C (500 mg), vitamin E (400 IU), zinc (25 mg), copper (2 mg), lutein (10 mg) and zeaxanthin (2 mg).

No positive effect of adding further supportive preparations, specifically beta-carotene and omega-3 supplements, was confirmed [41]. This supportive therapy is not recommended for patients with a finding of bilateral fibrosis in the macula or central geographic atrophy.

Further alternative therapies for intermediate and advanced forms of AMD without CNV are: photobiomodulation and rheopheresis. Rheopheresis of blood plasma is reserved for the treatment of AMD with an accumulation of soft drusen and drusenoid ablation of the retinal pigment epithelium. Rheopheresis may retard or alleviate the development of the aforementioned changes by influencing microcirculation, thus by improving the perfusion of the choroid and retina while reducing the viscosity of blood plasma [42–44].

An important subject of interest in recent years is intravitreal pharmacotherapy of the advanced phase of AMD with geographic atrophy. This frequently (monthly) applied intravitreal therapy acts by inhibition on various levels, slowing the progression of geographic atrophy in the macula. Some studies have not been successful [45], others have demonstrated partial effectiveness (on average approximately 20% slowing of progression of GA) and have obtained FDA approval in the USA. These are the molecules pegcetacoplan and avacincaptad pegol [46,47]. However, this treatment for GA has not yet been approved by the European Medicines Agency (EMA).

### 5.3 Therapy of advanced AMD with CNV (neovascular AMD)

We try to commence therapy of choroidal neovascular membrane in the macular localization as soon as possible after clinical activity of the disease has been confirmed.

Timely therapeutic intervention produces better functional and anatomical results, with a smaller number of follow-up examinations and interventions.

- a) **Observation.** In the case of clinically inactive CNV (quiescent CNV) we do not indicate treatment, only regular monitoring is recommended within a range of 3–6 until the time of clinical development of affliction [37].
- b) **Anti-VEGF therapy.** Injected intravitreal anti-VEGF pharmacotherapy is the method of choice for neovascular AMD [48]. Anti-VEGF therapy is currently provided in instituted application centers (“care centers”) in the Czech Republic, which are bound by the conditions of payment set by the State Institute for Drug Control, and treatment is covered financially under these conditions from the resources of public health insurance.
- c) **Surgical treatment.** Pars plana vitrectomy (PPV) is indicated in two basic situations associated with neovascular form of AMD. These are findings of vitreomacular adhesion, traction of the separating vitreous or presence of an epimacular membrane, which may significantly reduce the effect of anti-VEGF therapy. A second indication for PPV is the onset of acute subretinal hemorrhage in connection with the activity of CNV. In this case timely indication of PPV with subretinal instillation of a recombinant tissue plasminogen activator (rTPA) and tamponade with expansive gas can substantially improve the prognosis for preservation of useful central vision [49]. Upon subsequent fulfilment of the indication criteria the patient may be placed within the regimen of center treatment.
- d) **Photodynamic therapy (PDT) with verteporfin.** This is not recommended for subfoveal CNV after the commencement of anti-VEGF therapy. In most cases this technique does not effectively avert severe losses of sight [50], and as a consequence it is currently recommended in other indications, e.g. for pachychoiroid spectrum disorders.
- e) **Destructive methods.** It is theoretically possible also to use photothermic destruction by direct laser photocoagulation in the treatment of extrafoveal CNV. However, in as many as 50% of cases this technique produces complications in the sense of persistence or recurrence of neovascularization, and therefore cannot be recommended in the era of anti-VEGF therapy [51]. Other techniques of direct destruction of CNV such as transpupillary thermotherapy (TTT), radiation methods or surgical extraction of neovascular tissue are also not recommended. In the great majority of cases they lead to permanent damage to the macular landscape, with a deterioration of visual functions.

#### 5.3.1 Fundamental principles and phases of application of anti-VEGF preparations

**Commencement of therapy** – loading phase. Therapy is commenced intensively in a fixed regimen. The effect of treatment during the loading phase has a decisive influence on the future development of the disease and the frequency of subsequent therapy.

**Continuation of therapy** – in continued therapy fo-

Following the initial intensive phase we use various dosing regimens, which we divided into reactive and proactive regimens.

The least effective used regimen is the reactive pro re nata (PRN – according to requirement) regimen, in which the pharmaceutical is applied at irregular intervals, always only upon demonstrated activity of the disease. Today it is rarely used due to problematic planning, the required higher frequency of follow-up examinations and the low effectiveness of this reactive therapy.

A regimen at the opposite end of the spectrum of the therapeutic approaches is the fixed regimen (FIX). This is a highly proactive regimen, in which the patient is treated at regular, fixed intervals. From the perspective of both the patient and the application center, the management of therapy is considerably simplified by this regimen, though it may lead to overtreatment of the patient.

In between these two application models is a loose proactive regimen – treat and extend (TaE), which is unequivocally the preferred and most widely used dosing regimen used today. After the loading phase, the interval of further applications is progressively extended or shortened based on the current individual finding, until the ideal interval of treatment for the patient is determined using this method.

**Change of therapy** – switch. In a situation in which the treatment used hitherto is not anatomically or functionally successful, or in cases where it is necessary to apply an anti-VEGF preparation extremely frequently in order to maintain control over the disease, it is possible to consider a change of medication. This procedure is referred to as a switch (this term is also commonly used within the Czech environment). Discussions are ongoing worldwide concerning the conditions for switch of therapy and its timing [52]. In our opinion the following constitute reasons for switch of therapy:

- a) Non-response – worsening of finding or zero response to treatment in the first 4 months.
- b) Suboptimal response – limited, insufficient anatomical and functional response even upon shortening of the intervals of treatment, in which there is a danger of irreversible changes of tissue.
- c) Impossibility of further shortening of intervals of applications – this reason ensues from the SPC of the used medications, which are defined by the minimum interval of treatment in the period following the loading phase.
- d) Tachyphylaxis – decrease of effectiveness of therapy following an initial beneficial effect. Mostly associated with long-term application of a specific preparation.
- e) Intolerance of medication – incidence of adverse effects in connection with a specific type of preparation. In particular this concerns immune – inflammatory reactions to the pharmaceutical in question.
- f) Patient compliance with therapy – when the patient has limited possibilities to attend very frequent therapy it is possible to consider a switch to a preparation with an expected greater effect and longer intervals between applications.

**Termination of therapy** – there is a professional consensus on the definition of the conditions for terminating

therapy, which is reflected by the current valid wording of the indication restrictions for financial coverage for all preparations used today. According to this definition, therapy is terminated if it is not possible to expect any further effect of therapy on the basis of the clinical finding.

### 5.3.2. Anti-VEGF preparations for the treatment of neovascular form of AMD – in alphabetical order:

1. **Aflibercept (2 mg, therapeutic dose 0.05 ml)**  
Trap antibody molecule targeted at receptors for VEGF-A, VEGF-B and PlGF. In the VIEW 1 and VIEW 2 trials, aflibercept was applied after loading in a fixed interval of once every two months [53]. The trials demonstrated that aflibercept was not inferior in comparison with ranibizumab, which was applied in a dosage of once per month. In actual clinical practice it is used in the continuation phase of therapy in a fixed regimen every two months, or in an individualized Treat and Extend regimen with an interval of individual applications of up to four months.
2. **Aflibercept (8 mg, therapeutic dose 0.07 ml)**  
Trap receptor for VEGF-A, VEGF-B and PlGF. In the PULSAR trial, aflibercept 8mg was applied after loading in a fixed interval of once every three or four months [54]. The trial demonstrated that aflibercept was not inferior in a comparison of both branches, in which aflibercept 2 mg was applied after loading in a fixed regimen of once every two months. Based on the results of the second year of the trial, it is possible to apply aflibercept 8 mg in an interval of four to six months while maintaining similar effectiveness as with the original variant of the pharmaceutical (2 mg).
3. **Brolucizumab (6 mg, therapeutic dose 0.05 ml)**  
Small fragment of anti-VEGF-A antibody with high affinity to receptors and large degree of penetration into tissue. In the HAWK and HARRIER trials brolucizumab was compared against aflibercept 2 mg in a dosage of once every two months [55]. Brolucizumab was demonstrated not to be inferior in both dosing branches of continuation therapy – every two and every three months. Nevertheless, brolucizumab is associated with a higher risk (in up to 4% of patients) of incidence of immune-inflammatory ocular complications (sterile uveitis, vitritis, vasculitis, occlusive vasculitis).
4. **Faricimab (6 mg, therapeutic dose 0.05 ml)**  
Fragment of antibody acting against VEGF-A and simultaneously against Angiopoietin 2 (Ang-2). In the TENAYA and LUCERNE trials it was compared against aflibercept 2 mg in a dosage of once every two months [56]. Faricimab was demonstrated not to be inferior in all three dosing branches (application once every two, three or four months), with the possibility of extension according to the development of the disease. The majority of the patients in this trial had an application interval of longer than three months in the second year of treatment.
5. **Ranibizumab (0.5 mg, therapeutic dose 0.05 ml)**  
Fragment of antibody acting against VEGF-A. In the ANCHOR and MARINA trials ranibizumab was demonstrated to be clearly superior in a comparison against sham and

PDT [57,58]. In actual clinical practice, an individualized application Treat and Extend regimen is most frequently applied for ranibizumab. In comparison with other anti-VEGF molecules it has the lowest effectiveness, and for a comparable result of treatment it must be used in a higher frequency of applications. At present it is now possible also to use biosimilar products of ranibizumab.

### **5.3.3. Technique of intravitreal application of anti-VEGF preparations**

#### **a. Application venue**

Worldwide intravitreal applications are performed under the following conditions: application in surgery, in special application room (clean room) or operating theater. With regard to safety, above all with regard to evaluating the incidence of post-application endophthalmitis, there is no difference between these venues. This is confirmed by numerous studies from actual clinical practice [59–62].

For intravitreal therapy centers in the Czech Republic we recommend a special application room (clean room), which is the most widely used overall in Europe.

#### **b. Antibiotic prophylaxis**

At present the benefit of using local antibiotics (ATB) preoperatively, perioperatively and postoperatively has not been sufficiently confirmed. We do not consider an ATB preparation in any form to be essential [63–65].

#### **c. Disinfection of area of eye, eyelids and conjunctival sac**

Povidone-iodine is used for disinfection of the eye and the surrounding area and for rinsing the conjunctival sac, for disinfection of the eyelids in a 10% concentration and for disinfection of the conjunctival sac in a 5% concentration. In the case of disinfection of the eyelids and the surrounding area of the eye no greater safety was demonstrated, and it is therefore not essentially necessary [66,67].

However, rinsing of the conjunctival sac is absolutely essential and demonstrably increases the safety of the procedure. Povidone-iodine should be left to act for at least 30 seconds [68–70].

For patients hypersensitive to povidone-iodine it is possible to use chlorhexidine as an alternative disinfecting agent.

#### **d. Mouthpiece and speaking during application**

During the course of the procedure it is recommended to minimize speaking between the patient and the attending physician, and to use a surgical mask. Aerosol dispersion from the oral or nasal cavity may lead to contamination of the operating field and is generally the most frequent source of infection [68].

#### **e. Eye speculum**

This is not a necessary condition for correct application. An alternative is manual fixation of the eyelid or use of a cotton-wool bud [71–73].

#### **f. Intravitreal injection**

A 30G syringe is most often used. According to the literature, the length of the needle is not of fundamental significance for the safety of the application [74]. The localization of the injection should be between the direct vertical and horizontal muscle, approx. 3.5–4.0 mm from the limbus. The choice of precise quadrant is based on the patient's individual requirements

and the discretion of the attending physician. The injection is most frequently applied in a direction towards the center of the eye, with a small shift of the conjunctiva. In the case of repeated multiple applications it is appropriate to alternate the place of injection. A fundamental factor for limiting the risk of infection is to prevent contamination of the needle from the edge of the eyelid (margin, eyelashes etc.) [75].

#### **g. Surgical gloves and mask**

The WHO guidelines on hand hygiene in healthcare state that hand hygiene and surgical gloves are required as standard for surgical procedures [76].

There are no prospective randomized data on the use of sterile or non-sterile gloves and surgical masks for intravitreal applications. Concordantly with the opinion of the panel of experts, we recommend the use of sterile gloves, while we consider the use of a surgical mask optional [77].

#### **h. Covering the eye after intraocular application**

At present this is no longer used as standard. Application of a protective cover on the eye after application depends on the preference of the attending physician and the customs/guidelines of the center [78].

#### **i. Bilateral injection**

From the data presented in the current literature, bilateral intravitreal application on the same day is considered a regular procedure [79]. However, bilateral application should always be carefully considered, and each eye should be treated as a separate procedure – preparation of the operating field, change of gloves, new single-use instruments.

## **6. Management of treatment of AMD**

The aim of AMD treatment is to attain the optimal therapeutic response with a minimal number of injections with regard to the burden placed on the patients, as well as the providers and payers of healthcare. The most recent preparations (aflibercept 8 mg and faricimab) attain the therapeutic targets (improvement of visual acuity and the clinical finding) within registration and comparative studies, with a smaller number of injections overall than ranibizumab. At the same time they have a significantly higher proportion of patients treated at intervals of longer than 8 weeks, and in a significant proportion of patients reach even longer intervals (16 to 24 weeks) without the need for monitoring visits in the interim period [54,56].

The total costs for care are therefore significantly lower, even despite the higher price/more expensive coverage of modern pharmaceuticals [80–82], also in the case of treatment of similar diagnoses (DME, RVO) [83–86]. At a hypothetically same price/coverage of pharmaceutical preparations, it is possible to expect an unequivocal benefit for all subjects involved (patients, healthcare facilities, payers of healthcare) upon the use of these modern pharmaceuticals with longer therapeutic intervals.

Treatment (and monitoring) in longer intervals also fully corresponds to the goal of attaining full physical, mental and social well-being according to the WHO definition of health. Last but not least it brings a significant saving not only on the direct costs of these visits, but also on

## REFERENCES

- Klein R, Klein BE, Linton KL. Prevalence of age-related maculopathy. The Beaver Dam Eye Study. *Ophthalmology*. 1992;99(6):933-943.
- Kahn HA, Leibowitz HM, Ganley JP, et al. The Framingham Eye Study. I. Outline and major prevalence findings. *Am J Epidemiol*. 1977;106(1):17-32.
- Sommer A, Tielsch JM, Katz J, et al. Racial differences in the cause-specific prevalence of blindness in east Baltimore. *N Engl J Med*. 1991;325(20):1412-1417.
- Friedman DS, O'Colmain BJ, Munoz B, et al. Prevalence of age-related macular degeneration in the United States. *Arch Ophthalmol*. 2004;122(4):564-572.
- Congdon N, O'Colmain B, Klaver CC, et al. Causes and prevalence of visual impairment among adults in the United States. *Arch Ophthalmol*. 2004;122(4):477-485.
- Wong WL, Su X, Li X, et al. Global prevalence of age-related macular degeneration and disease burden projection for 2020 and 2040: a systematic review and meta-analysis. *Lancet Glob Health*. 2014;2(2):e106-116.
- Solomon SD, Lindsley K, Vedula SS, Krzystolik MG, Hawkins BS. Anti-vascular endothelial growth factor for neovascular age-related macular degeneration. *Cochrane Database Syst Rev*. 2019;3:CD005139.
- Guidelines of American Academy of Ophthalmology (AAO). Available from: <https://www.aao.org/preferred-practice-pattern/age-related-macular-degeneration-ppp-2020>
- Guidelines of National Institute for Health and Care Excellence (NICE). Available from: <https://www.nice.org.uk/guidance/ng82>
- Guidelines of Royal College of Ophthalmologists (RCOphth). Available from: <https://www.rcophth.ac.uk/wp-content/uploads/2019/09/AMD-Guidelines-Sept-2018-FINAL-1.pdf>
- Tomany SC, Wang JJ, Van Leeuwen R, et al. Risk factors for incident age-related macular degeneration: pooled findings from 3 continents. *Ophthalmology*. 2004;111(7):1280-1287.
- Thornton J, Edwards R, Mitchell P, Harrison RA, Buchan I, Kelly SP. Smoking and age-related macular degeneration: a review of association. *Eye*. 2005;19:935-944.
- Khan JC, Thurlby DA, Shahid H, et al. Smoking and age related macular degeneration: the number of pack years of cigarette smoking is a major determinant of risk for both geographic atrophy and choroidal neovascularisation. *Br J Ophthalmol*. 2006;90(1):75-80.
- Delcourt C, Michel F, Colvez A, Lacroux A, Delage M, Vernet MH. Associations of cardiovascular disease and its risk factors with age-related macular degeneration: the POLA Study. *Ophthalmic Epidemiol*. 2001;8(4):237-249.
- Fernandez AB, Wong TY, Klein R, et al. Age-related macular degeneration and incident cardiovascular disease: the Multi-Ethnic Study of Atherosclerosis. *Ophthalmology*. 2012;119(4):765-770.
- Hyman L, Schachat AP, He Q, Leske MC. Age-Related Macular Degeneration Risk Factors Study Group. Hypertension, cardiovascular disease, and age-related macular degeneration. *Arch Ophthalmol*. 2000;118(3):351-358.
- van Leeuwen R, Boekhoorn S, Vingerling JR, et al. Dietary intake of antioxidants and risk of age-related macular degeneration. *JAMA*. 2005;294(24):3101-3107.
- Fritsche LG, Igl W, Bailey JN, et al. A large genome-wide association study of age-related macular degeneration highlights contributions of rare and common variants. *Nat Genet*. 2016;48(2):134-143.
- Francis PJ, Klein ML. Update on the role of genetics in the onset of age-related macular degeneration. *Clin Ophthalmol*. 2011;5:1127-1133.
- Ferris FL, III, Wilkinson CP, Bird A, et al. Clinical classification of age-related macular degeneration. *Ophthalmology*. 2013;120(4):844-851.
- Gass JDM. *Stereoscopic Atlas of Macular Diseases: Diagnosis and Treatment*. 4th ed. St. Louis, MO: CV Mosby; 1997.
- Ryan SJ, Hinton DR, Schachat AP, Wilkinson CP, eds. *Retina*. 4th ed. St. Louis, MO: CV Mosby; 2005.
- Chew EY, Clemons TE, Agron E, et al. Age-Related Eye Disease Study Research Group. Ten-year follow-up of age-related macular degeneration in the age-related eye disease study: AREDS report number 36. *JAMA Ophthalmol*. 2014;132(3):272-277.
- Ferris FL, Davis MD, Clemons TE, et al. Age-Related Eye Disease Study (AREDS) Research Group. A simplified severity scale for age-related macular degeneration: AREDS report number 18. *Arch Ophthalmol*. 2005;123(11):1570-1574.
- Klein ML, Francis PJ, Ferris FL, III, Hamon SC, Clemons TE. Risk assessment model for development of advanced age-related macular degeneration. *Arch Ophthalmol*. 2011;129(12):1543-1550.
- Klein R, Klein BE, Jensen SC, Meuer SM. The five-year incidence and progression of age-related maculopathy: the Beaver Dam Eye Study. *Ophthalmology*. 1997;104(1):7-21.
- Solomon SD, Jefferys JL, Hawkins BS, Bressler NM, Bressler SB. Submacular Surgery Trials Research Group. Risk factors for second eye progression to advanced age-related macular degeneration: SST report number 21. *Retina*. 2009;29(8):1080-1090.
- Sunness JS, Rubin GS, Applegate CA, et al. Visual function abnormalities and prognosis in eyes with age-related geographic atrophy of the macula and good visual acuity. *Ophthalmology*. 1997;104(10):1677-1691.
- Holz FG, Sadda SR, Staurengi G, et al; CAM Group. Imaging protocols in clinical studies in advanced age-related macular degeneration: recommendations from Classification of Atrophy Consensus Meetings. *Ophthalmology* 2017; 124(4):464-478.
- Holz FG, Strauss EC, Schmitz-Valckenberg S, van Lookeren Campagne M. Geographic atrophy: clinical features and potential therapeutic approaches. *Ophthalmology* 2014; 121(5):1079-1091.
- Sunness JS, Margalit E, Srikumaran D, et al. The long-term natural history of geographic atrophy from age-related macular degeneration: enlargement of atrophy and implications for interventional clinical trials. *Ophthalmology* 2007; 114(2):271-277.
- Pfau M, Lindner M, Goerdts L, Thiele S, et al; Fundus Autofluorescence in Age-Related Macular Degeneration Study Group. Prognostic value of shape-descriptive factors for the progression of geographic atrophy secondary to age-related macular degeneration. *Retina*. Epub ahead of print 2018 May 16.
- Macular Photocoagulation Study Group. Argon laser photocoagulation for neovascular maculopathy: five-year results from randomized clinical trials. *Arch Ophthalmol*. 1991;109(8):1109-1114.
- Yannuzzi LA, Sorenson J, Spaide RF, Lipson B. Idiopathic polypoidal choroidal vasculopathy (IPCV). *Retina*. 1990;10(1):1-8.
- Yannuzzi LA, Negrao S, Iida T, et al. Retinal angiomatous proliferation in age-related macular degeneration. *Retina*. 2001;21(5):416-434.
- Němec P, Kousal B, Löfflerová V. *Optická koherenční tomografie, 2. Přepřacované vydání*, Praha, Mladá fronta a.s., 2017, ISBN – 978-80-204-4414-1.
- Forte R, Coscas F, Serra R, Cabral D, Colantuono D, Souied EH. Long-term follow-up of quiescent choroidal neovascularisation associated with age-related macular degeneration or pachychoroid disease. *Br J Ophthalmol*. 2020 Aug;104(8):1057-1063.
- Vavvas DG, Small KW, Awh CC, Zanke BW, Tibshirani RJ, Kustra R. CFH and ARMS2 genetic risk determines progression to neovascular age-related macular degeneration after antioxidant and zinc supplementation. *Proc Natl Acad Sci U S A*. 2018;115(4):E696-E704.
- Evans JR, Lawrenson JG. Antioxidant vitamin and mineral supplements for preventing age-related macular degeneration. *Cochrane Database Syst Rev*. 2012(6):CD000253.
- Davis MD, Gangnon RE, Lee LY, et al. Age-Related Eye Disease Study Group. The Age-Related Eye Disease Study severity scale for age-related macular degeneration: AREDS report number 17. *Arch Ophthalmol*. 2005;123(11):1484-1498.
- Age-Related Eye Disease Study 2 Research Group. Lutein + zeaxanthin and omega-3 fatty acids for age-related macular degeneration: the Age-Related Eye Disease Study 2 (AREDS2) randomized clinical trial. *JAMA*. 2013;309(19):2005-2015.
- Langrová H, Rencová E, Bláha M, et al. Rheopheresis in the treatment of age-related macular degeneration. *Cesk Slov Oftalmol*. 2022 Winter;79(1):8-24.
- ASFA Guidelines, Special Issue-Clinical Applications of Therapeutic Apheresis-An Evidence Based Approach. 7th Edition\_JClinApher. 2016 Jun\_31(3):169-170.
- Rencová E, Bláha M, Studnička J, et al. Reduction in the drusenoid retinal pigment epithelium detachment area in the dry form of age-related macular degeneration 2.5 years after rheopheresis. *Acta Ophthalmol* 2013;91:406-408.
- Holz FG, Sadda SR, Busbee B, et al. Efficacy and Safety of Lampalizumab for Geographic Atrophy Due to Age-Related Macular Dege-

- neration: Chroma and Spectri Phase 3 Randomized Clinical Trials. *JAMA Ophthalmol.* 2018;136(6):666-677.
46. Heier JS, Lad EM, Holz FG, et al. OAKS and DERBY study investigators. Pegcetacoplan for the treatment of geographic atrophy secondary to age-related macular degeneration (OAKS and DERBY): two multicentre, randomised, double-masked, sham-controlled, phase 3 trials. *Lancet.* 2023 Oct 21;402(10411):1434-1448.
  47. Khanani AM, Patel SS, Staurenghi G, et al. GATHER2 trial investigators. Efficacy and safety of avacincaptad pegol in patients with geographic atrophy (GATHER2): 12-month results from a randomised, double-masked, phase 3 trial. *Lancet.* 2023 Oct 21;402(10411):1449-1458.
  48. Solomon SD, Lindsley K, Vedula SS, Krzystolik MG, Hawkins BS. Anti-vascular endothelial growth factor for neovascular age-related macular degeneration. *Cochrane Database Syst Rev.* 2019 Mar 4;3(3):CD005139.
  49. Oncel D, Oncel D, Mishra K, Oncel M, Arevalo JF. Current Management of Subretinal Hemorrhage in Neovascular Age-Related Macular Degeneration. *Ophthalmologica.* 2023;246(5-6):295-305.
  50. Cruess AF, Zlateva G, Pleil AM, Wiroszko B. Photodynamic therapy with verteporfin in age-related macular degeneration: a systematic review of efficacy, safety, treatment modifications and pharmacoeconomic properties. *Acta Ophthalmol.* 2009 Mar;87(2):118-132.
  51. Virgili G, Bini A. Laser photocoagulation for neovascular age-related macular degeneration. *Cochrane Database Syst Rev.* 2007 Jul 18;(3):CD004763.
  52. Amoaku WM, Chakravarthy U, Gale R, et al. Defining response to anti-VEGF therapies in neovascular AMD. *Eye (Lond).* 2015 Jun;29(6):721-731.
  53. Heier JS, Brown DM, Chong V, et al. VIEW 1 and VIEW 2 Study Groups. Intravitreal aflibercept (VEGF trap-eye) in wet age-related macular degeneration. *Ophthalmology.* 2012 Dec;119(12):2537-2548.
  54. Lanzetta P, Korobelnik JF, Heier JS, et al. PULSAR Investigators. Intravitreal aflibercept 8 mg in neovascular age-related macular degeneration (PULSAR): 48-week results from a randomised, double-masked, non-inferiority, phase 3 trial. *Lancet.* 2024 Mar 23;403(10432):1141-1152.
  55. Dugel PU, Koh A, Ogura Y, et al. HAWK and HARRIER Study Investigators. HAWK and HARRIER: Phase 3, Multicenter, Randomized, Double-Masked Trials of Brolicizumab for Neovascular Age-Related Macular Degeneration. *Ophthalmology.* 2020 Jan;127(1):72-84.
  56. Khanani AM, Kotecha A, Chang A, et al. TENAYA and LUCERNE Investigators. TENAYA and LUCERNE: Two-Year Results from the Phase 3 Neovascular Age-Related Macular Degeneration Trials of Faricimab with Treat-and-Extend Dosing in Year 2. *Ophthalmology.* 2024 Feb 19;S0161-6420(24)00134-9.
  57. Rosenfeld PJ, Brown DM, Heier JS, et al. MARINA Study Group. Ranibizumab for neovascular age-related macular degeneration. *N Engl J Med.* 2006 Oct 5;355(14):1419-1431.
  58. Brown DM, Michels M, Kaiser PK, Heier JS, Sy JP, Ianchulev T; ANCHOR Study Group. Ranibizumab versus verteporfin photodynamic therapy for neovascular age-related macular degeneration: Two-year results of the ANCHOR study. *Ophthalmology.* 2009 Jan;116(1):57-65.e5.
  59. Rayess N, Rahimy E, Storey P, et al. Postinjection endophthalmitis rates and characteristics following intravitreal bevacizumab, ranibizumab and aflibercept. *Am J Ophthalmol.* 2016; 165:88-93.
  60. Pilli S, Kotsolis A, Spaide RF, et al. Endophthalmitis associated with intravitreal anti-vascular endothelial growth factor therapy injections in an office setting. *Am J Ophthalmol.* 2008; 145:879-882.
  61. Freiberg FJ, Brynskov T, Munk MR, et al. Low endophthalmitis rates after intravitreal anti-vascular endothelial growth factor injections in an operation room: a retrospective multicenter study. *Retina.* 2017; 37:2341-2346.
  62. Brynskov T, Kemp H, Sorensen TL. No cases of endophthalmitis after 20,293 intravitreal injections in an operating room setting. *Retina* 2014; 34:951-957.
  63. Schwartz SG, Flynn HW, Grzybowski A. Controversies in topical antibiotics use with intravitreal injections. *Curr Pharm Des.* 2015;21:4703-4706.
  64. Schwartz SG, Grzybowski A, Flynn HW Jr. Antibiotic prophylaxis: different practice patterns within and outside the United States. *Clin Ophthalmol.* 2016;10:251-256.
  65. Benoist d'Azy C, Pereira B, Naughton G, Chiambaretta F, Dutheil F. Antibio prophylaxis in prevention of endophthalmitis in intravitreal injection: a systematic review and meta-analysis. *PLoS One.* 2016;11:e0156431.
  66. Aiello LP, Brucker AJ, Chang S, et al. Evolving guidelines for intravitreal injections. *Retina* 2004;24:S3-S19.
  67. Ali T, Jung K, Montan PG. Eyelid skin disinfecting and conjunctival bacteria in cataract surgery. *Acta Ophthalmol.* 2013;91:114-117.
  68. Wen JC, McCannel CA, Mochon AB, Garner OB. Bacterial dispersal associated with speech in the setting of intravitreal injections. *Arch Ophthalmol.* 2011;129:1551-1554.
  69. Berkelman RL, Holland BW, Anderson RL. Increased bactericidal activity of dilute preparations of povidone-iodine solutions. *J Clin Microbiol.* 1982;15:635-639.
  70. Wykoff CC, Flynn HW Jr, Rosenfeld PJ. Prophylaxis for endophthalmitis following intravitreal injection: antiseptics and antibiotics. *Am J Ophthalmol.* 2011;152:717-719.e712.
  71. Fineman MS, Hsu J, Spirn MJ, Kaiser RS. Bimanual assisted eyelid retraction technique for intravitreal injections. *Retina.* 2013;33:1968-1970.
  72. Rahimy E, Fineman MS, Regillo CD, et al. Speculum versus bimanual lid retraction during intravitreal injection. *Ophthalmology.* 2015;122:1729-1730.
  73. Shrier EM. Cotton-tip applicator lid retraction technique for controlled intravitreal injection. *Retina* 2014;34:1244-1246.
  74. Eaton AM, Gordon GM, Wafapoor H, Sgarlata A, Avery RL. Assessment of novel guarded needle to increase patient comfort and decrease injection time during intravitreal injection. *Ophthalmic Surg Lasers Imaging Retina.* 2013;44:561-568.
  75. Mayer CH, Fung A, Saxena S, Holz FG. Steps for a safe intravitreal injection technique. *Retinal Physician.* 2009. <http://www.retinalphysician.com/articleviewer.aspx?articleid=103195>
  76. Berkelman RL, Holland BW, Anderson RL. Increased bactericidal activity of dilute preparations of povidone-iodine solutions. *J Clin Microbiol.* 1982;15:635-639.
  77. Avery RL, Bakri SJ, Blumenkranz MS, et al. Intravitreal injection technique and monitoring: updated guidelines of an expert panel. *Retina.* 2014;34:51-518.
  78. McCannel CA. Meta-analysis of endophthalmitis after intravitreal injection of anti-vascular endothelial growth factor agents: causative organisms and possible prevention strategies. *Retina.* 2011;31:654-661.
  79. Green-Simms AE, Ekdawi NS, Bakri SJ. Survey of intravitreal injection techniques among retinal specialists in the United States. *Am J Ophthalmol.* 2011;151:329-332.
  80. Yanagi Y, Tsujimura J, Ohno S, et al. Cost-effectiveness analysis of bispecific antibody faricimab for treatment of neovascular age-related macular degeneration and diabetic macular edema in Japan. *J Med Econ.* 2025 Dec;28(1):448-459. doi: 10.1080/13696998.2025.2478755
  81. Quist SW, Nab H, Postma M, et al. A cost-minimization analysis of anti-VEGFs for the treatment of neovascular age-related macular degeneration in the Netherlands. *Graefes Arch Clin Exp Ophthalmol.* 2025;263:327-345. <https://doi.org/10.1007/s00417-024-06588-6>
  82. El-Dahiyat F, Eljilany I. Cost-Minimization Analysis of Ranibizumab Versus Aflibercept for Treating Saudi Patients With Visual Impairment Owing to Age-Related Macular Degeneration or Diabetic Macular Edema. *Value Health Reg Issues.* 2020 Sep;22:23-26. doi: 10.1016/j.vhri.2019.09.007
  83. Bührer C, Paling T, Gale R, et al. Cost-Effectiveness of Faricimab in the Treatment of Diabetic Macular Oedema (DMO): A UK Analysis. *Pharmacoeconomics Open.* 2024;8:445-457. <https://doi.org/10.1007/s41669-023-00465-4>
  84. Diles D, Wong D, Gizicki R, Icente C, Bührer C. Cost-Effectiveness of Faricimab in Canada for the Treatment of Patients With Macular Edema Secondary to Retinal Vein Occlusion. *Value in Health.* 2024;27(12): S197.
  85. Casselholm de Salles M, Amrén U, Kvanta A, Epstein DL. Injection frequency of aflibercept versus ranibizumab in a treat-and-extend regimen for central retinal vein occlusion: A Randomized Clinical Trial. *Retina.* 2019;39(7):1370-1376.
  86. Hykin P, Prevost AT, Vasconcelos JC, et al. Clinical Effectiveness of Intravitreal Therapy With Ranibizumab vs Aflibercept vs Bevacizumab for Macular Edema Secondary to Central Retinal Vein Occlusion: A Randomized Clinical Trial. *JAMA Ophthalmol.* 2019;137(11):1256-1264.